

# Madridge Journal of Case Reports and Studies

ISSN: 2639-4553

Case Report Open Access

# Multiple Ileal Atresia with Total Colonic Atresia, A Case Report

Sarah Magdy Abdelmohsen<sup>1\*</sup>, and Osman MA<sup>2</sup>

Pediatric Surgery, Aswan University Hospital, Egypt

<sup>2</sup>Headmaster of Pediatric Surgery, Assiut University Hospital, Egypt

## Article Info

#### \*Corresponding author: Sarah Magdy Abdelmohsen

Assistant Lecturer
Pediatric Surgery Department
Aswan University Hospital

Tel: +201012069422

E-mail: sosoramily@yahoo.com

**Received:** June 20, 2017 **Accepted:** June 24, 2017 **Published:** June 30, 2017

**Citation:** Abdelmohsen SM, Osman MA. Multiple Ileal Atresia with total Colonic Atresia, A Case Report. *Madridge J Case Rep Stud.* 2017; 1(1): 16-19. doi: 10.18689/mjcrs-1000104

**Copyright:** © 2017 The Author(s). This work is licensed under a Creative Commons Attribution 4.0 International License, which permits unrestricted use, distribution, and reproduction in any medium, provided the original work is properly cited.

Published by Madridge Publishers

#### Abstract

#### Introduction

Intestinal atresia usually detected in the third trimester of pregnancy with different etiologies report by different authors.

#### **Case report**

We had a unique case of multiple ileal atresia, atresia associated with cardiac anomaly and dysmorphic features. Our case had genetic predispositions as she is the 3rd offspring of a consanguineous parent. The 2nd offspring was also a female and died due to neonatal intestinal obstruction.

Histopathological examination of our case showed total colon mucosal atrophy associated with absent ganglion cells and disappearance of myenteric plexus. So, we suggest a presence of association for colonic atresia and absent ganglion cells.

#### **Conclusion**

Is there a need to modify the usual classification of intestinal atresia?

We recommend that early diagnosis and treatment is important to improve the prognosis in colonic atresia.

Keywords: Multiple ileal atresia; Colonic atresia; Colonic aganglinosis.

#### Introduction

Atresia—derived from the Greek components *a*- ("no" or "without") and tresis ("hole" or "orifice")—refers to a congenital obstruction with complete occlusion of the intestinal lumen; it accounts for 95% of obstructions [1-5].

Colonic atresia (CA) is a rare cause of congenital bowel obstruction, on average 1 case per year of colonic atresia is being seen in most of the pediatric surgical centers [6]. An incidence (colonic atresia) of 1 in 20,000 lives births and comprise for 1.8–15% of all cases of bowel atresia in newborns [7-9]. The coexistence of colonic atresia and absent ganglia at histopathological examination presents an etiological and diagnostic challenge.

We report a case of multiple ilealatresia with total colonic obstruction associated multiple congenital anomalies for further study.

# Case report

A 5-day old female infant, born at  $\pm$  36 weeks gestation due to premature rupture of membrane because of polyhydramnios. She delivered by cesarean section, birth weight 2300 gms, AB +ve blood group.

Madridge J Case Rep Stud. ISSN: 2639-4553 16

The infant admitted to a neonatal unit at Aswan City, Upper Egypt, at the end of 2<sup>nd</sup>birthday due to failure to a passage of meconium and vomiting twice.

The infant parents are relatives, from a rural area of Aswan, Upper Egypt. Her mother is 22 years old, has one normal living son and previous daughter complained of neonatal intestinal obstruction operated at Assiut University Hospital then died at the end of 2<sup>nd</sup>week postoperative at Assuit University Neonatal Unit.

No drugs or infection exposure was documented during pregnancy. The mother developed polyhydramnios at the  $3^{\rm rd}$  trimester.

The infant was transferred to our Aswan University Neonatal Unit at the 4<sup>th</sup>birthday.

Physical examination showed pale neonate without jaundice or cyanosis. Skin mottling, dysmorphic features (frontal bossing, law set ear, depressed nasal bridge, receding mandible).

Chest examination was clinically free.

Heart examination showed audible ejection systolic murmurs, Echocardiography revealed atrial septal (ASD) 5mm.

Abdominal examination showed marked abdominal distension accompanied by hypoactive intestinal sounds.

The anus was present in its normal position. We tried to introduce small caliber flexible tube into the anus but it's stopped after one and a half cm from the anus, we tried to inject warm saline inside the flexible rectal tube but all saline gone outside the anus.

Abdominal and chest x-ray revealed small bowel gaseous distension.

The gastrografin enema did not do due to spillage out of all gastrografin solution from the anus.

CT abdomen with contrast revealed moderately distended stomach as well as small bowel loops with collapsed ascending, transverse and descending colon.

Laparotomy was done by transverse upper abdominal incision extending over both rectus abdominis muscles, there was dilated small bowel loops with multiple ileal atresia started 8-9cm from the ileocaecal junction, the multiple ileal atresia were due to multiple mucosal webs 1-2 cm between each other with intact mural wall associated with V shape mesenteric defect.

Exploration of ascending, transverse, descending colon revealed total colonic atresia by obliterated mucosal lumen all over the whole length of the colon with a just patent rectum and anus.

Terminal ileostomy was carried out. The atretic part of ileum and whole obliterated colon were sent for pathological examination which revealed the surface mucosa of the affected ileal segments show marked decrease lumen caliber with uniform villous atrophy. The affected colonic loop exhibits total mucosal atrophy. The submucosa of both ileum segment and colon show extensive fibrosis and congestion with depletion of ganglion cells. The musculosa revealed hypertrophy of circular muscles

and disappearance of myenteric plexus.

Postoperative the infant started passing from ileostomy at the 2<sup>nd</sup>postoperative day, gradual oral feeding started at 4<sup>th</sup> postoperative day.

At the 10<sup>th</sup> postoperative day, the general condition of the neonate started to deteriorate with septic shock and apnea developed due to hospital acquired an infection. WBCs increased from 9.000 mcl at times of admission up to 35,000 mcl, the infant developed thrombocytopenia, recurrent attacks of hypothermia, hypoglycemia with hemodynamic instability.

Respiratory distress developed with subcostal retractions accompanied by continuing the decrease in oxygen saturation until the neonate shifted from nasal oxygenation to mechanical ventilation.

The infant received 3<sup>rd</sup> generation cephalosporin, ampicillin, aminoglycoside antibiotic and died at the 12<sup>th</sup> postoperative day from respiratory failure before blood sample was taken for culture analysis.



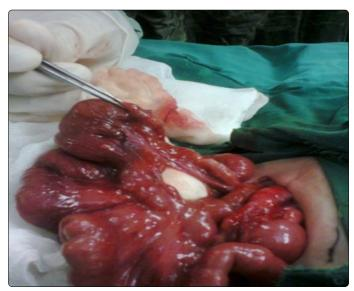

Figure 1. Discrepancy between proximal dilated bowel and distal collapsed ileal segment, V shape mesenteric defect.



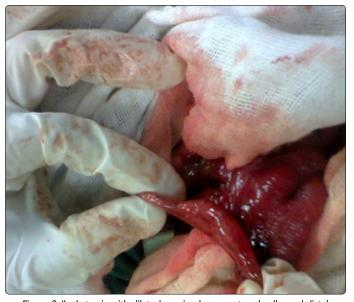

Figure 2. Ileal atresia with dilated proximal segment and collapsed distal segmeant.



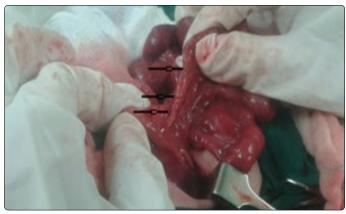

Figure 3. Distal collapsed ileal segment with multiple atresia (arrows), ileoceacal junction, appendix and collapsed caecum.

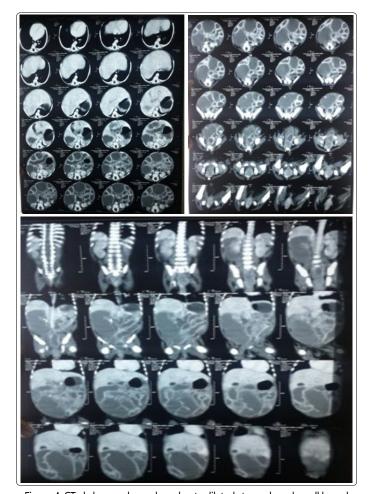

Figure 4. CT abdomen showed moderate dilated stomach and small bowel loops.



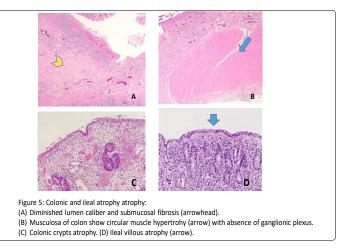

## **Discussion**

Intestinal atresia usually detected in the third trimester of pregnancy [1]. The diagnosis of Ileal atresia may be difficult. Polyhydramnios is not routinely present and is more common with jejunal rather than Ileal atresia [10]

Louw et al were believed that the etiological basis of colonic atresia to be a vascular insult to the mesenteric vessels during fetal development [2]. A 2005 study suggests that defects in the fibroblast growth factor 10 (FGF10) pathways may be involved [3].

A report by Benawra et al. [4] of three cases occurring amongst first-degree relatives of a family supports a genetic basis. Here in our case the parents are relatives and had previous female neonate died postoperatively due to intestinal obstruction. Also, our case had multiple congenital anomalies started from dysmorphic features, cardiac anomalies to GIT anomalies. Also, we support the vascular insult theory as our case had a defect of mesentery at the ileal segment atresia and the question is the genetic predispositions have a role in intrauterine vascular insults and intestinal atresia?

Multiple atresias have been described in infant of mothers with graft-versus-host disease and immunosuppression and those with malformations processes that are likely due to autosomal recessive transmission [11,12]. which supports the theory of genetic basis.

Colonic atresia has been associated with numerous anomalies, including omphalocele, gastroschisis, exomphalos, vesicointestinal fistula, Hirschsprung's disease and imperforate anus, as well as choledochal cyst [13-17].

In our case, the whole colon was atretic with mucosal atrophy but with intact mural wall associated with absent ganglion cells and disappearance of myenteric plexus, does there any relation between absent ganglion cells and colonic atresia? Further studies need for an answer this question?

Grosfeld et al. classification of intestinal atresia, which is currently the most commonly used classification scheme [18]:

- Type I Membrane
- Type II Blind ends joined by fibrous cord
- Type IIIa Disconnected blind end

#### Madridge Journal of Case Reports and Studies

- Type IIIb Apple-peel deformity
- Type IV Multiple, string of sausages

At our case, the classification is a complex between type I and type IV as the ilealatresia was multiple associated with a defect in mesentery but with an intact mural wall, also it associated with total colonic atresia, so, we think that we in need to a modified specific classification for multiple intestinal atresia.

The delay in diagnosis of colonic atresia beyond 4 days may result in mortality as high as 100% (19). Our case was transferred late to Aswan University Neonatal Unite due to a limited number of our incubators. Finally, our case is one of the rare cases of multiple intestinal atresia with complete total colonic lumen occlusion associated with the disappearance of myenteric plexus.

## **Conclusion**

Is there a need to modify the usual classification of intestinal atresia? Is there an association for colonic atresia with absent ganglion cells and disappearance of myenteric plexus? We need more advanced research about this association. Also, we believe in genetic association for intestinal atresia and needs more study about the responsible gene mutation. We recommend that early diagnosis and treatment is important to improve the prognosis in colonic atresia.

# Acknowledgement

To Dr. Marwa T. Hussien pathologist at South Egypt Cancer Institute, Assiut University, Assiut, Egypt for her microscopic photo picture.

## References

- Shalkow J, Eugene Kim S. Small Intestinal Atresia & Stenosis: Pediatrics. Surgery Sections. 2017; 27
- Louw JH, Barnard CN. Congenital intestinal atresia: observations on its origin. Lancet. 1955; 266: 1065-1067. doi: 10.1016/S0140-6736(55)92852-X
- Fairbanks TJ, Kanard RC, Del Moral PM, et al. Colonic atresia without mesenteric vascular occlusion. The role of the fibroblast growth factor 10 signaling pathway. J Pediatr Surg. 2005; 40(2): 390-396. doi: 10.1016/j. jpedsurg.2004.10.023

- Benawra R, Puppala BL, HH Mangruten C, Booth A. Bassuk Familial occurrence of congenital colonic atresia. *J Pediatr*. 1981; 99(4): 435-436. doi: 10.1016/S0022-3476(81)80340-X
- O'Neill JA, Rowe MI, Grosfeld JL, et al. Duodenal atresia and stenosis eds. *Pediatric Surgery*. 5th ed. St Louis: Mosby; 1998.
- Mirza B, Iqbal S, Ijaz L. Colonic atresia and stenosis: our experience. J Neonat Surg. 2012; 1: 4.
- Vecchia LKD, Grosfeld JL, West KW, Rescorla FJ, Scherer LR, Engum SA. Intestinal atresia and stenosis: a 25 year experience with 277 cases. Arch Surg. 1998; 133(5): 490-7. doi: 10.1001/archsurg.133.5.490
- Davenport M, Bianchi A, Doig CM, Gough DC. Colonic atresia: current results of treatment JR. Coll Surg Edinb. 1990; 35: 25-28.
- Oldham KT, Arca MJ. In: Grosfeld JL O'Neill JA, Coran AG, Fonkalsrud EW, Caldamone AA. editors. *Pediatric Surgery*. Chicago: Year Book. 2006; 1493-1501.
- Romero R, Pilu G, Jeanty P, et al. Prenatal diagnosis of congenital anomalies. Los Altos, CA, Appleton & Lange, 1988; 240.
- Walker MW, Lovell MA, Kelly TE, et al. Multiple areas of intestinal atresia associated with immunodeficiency and posttransfusion graft-versus-host disease. J Pediatr. 1993; 123(1): 93-5. doi: 10.1016/S0022-3476(05)81547-1
- Kimble RM, Harding JE, Kolbe A. Jejuno-ilealatresia, an inherited condition? Pediatr Surg Int. 1995; 10: 400-403. doi: 10.1016/S0022-3468(96)90777-0
- 13. Dewan PA, Colonic atresia PPuri (Ed.), Newborn Surgery, Butterworth-Heinemann. *Oxford*. 1991; 318-323.
- Al-Wafi A, Morris-Stiff G, Lari A. Colonic atresia secondary to a choledochalcyst. *Pediatr SurgInt*. 1998; 15: 422-23
- Lauwers P, Moens E, Wustenberghs K, et al. Association of colonic atresia and Hirschsprung's disease in the newborn: report of a new case and review of the literature. *Pediatr Surg Int.* 22(3): 281. doi: 10.1007/ s00383-005-1456-z
- Siu KL, Kwok WK, Lee WY, Lee A WH. Male newborn with colonic atresia and total colonic aganglionosis. *Pediatr Surg Int.* 1999; 15(2): 141-42. doi: 10.1007/s003830050538
- Wang KS, Cahill JL, Skarsgard ED. Omphalocele, colonic atresia, and Hirschsprung's disease: an unusual cluster of malformations in a single patient. *Pediatr Surg Int*. 2001; 218-20. doi: 10.1007/s003830000459
- Grosfeld JL, Ballantine TV, Shoemaker R. Operative management of intestinal atresia and stenosis based on pathologic findings. *J Pediatr Surg.* 1979; 14(3): 368-75. doi: 10.1016/S0022-3468(79)80502-3
- Kao HA, Lin CC, Huang FY, Yeh ML, Shih SL. Congenital atresia of the colon: A case report. Act a Pediatr Sin. 1987; 28: 120-22.

Madridge J Case Rep Stud. ISSN: 2639-4553